# Chest Tube and Drainage Management

WWW.RN.ORG®

Reviewed July, 2019, Expires July, 2021 Provider Information and Specifics available on our Website Unauthorized Distribution Prohibited

# ©2019 RN.ORG®, S.A., RN.ORG®, LLC

by Patricia Carroll, RN, BC, CEN, RRT Used with Written Permission by Jeffrey P. McGill

Throughout this monograph, the terms physician and surgeon are used for convenience. Depending on the practice setting, this role may be filled by an Advanced Practice Registered Nurse or Physician's Assistant. When describing the fluid-filled chambers of a chest drain, the word water is used for simplicity. Sterile water or sterile saline may be used unless contraindicated by the manufacturer.

At the completion of this self-study activity, the learner should be able to...

Describe the normal anatomy of the chest.

Explain the changes that occur in the thoracic cavity during breathing. identify abnormal conditions requiring the use of chest drainage. discuss the features of the traditional three-bottle chest drainage system.

Compare and contrast the traditional three-bottle chest drainage system with the self-contained disposable chest drainage units available today.

Recognize steps in setting up a chest drainage system.

Outline key aspects of caring for a patient requiring chest drainage. recognize four signs indicating a chest tube can be removed. summarize the use of autotransfusion with chest drain systems.

# **Anatomy Of The Chest**

## The Thorax

The thorax lies between the neck and the abdomen. The walls of the thoracic cavity are made up of the ribs laterally, the sternum anteriorly, and the thoracic vertebrae posteriorly. Internal and external intercostal muscles cover bony thoracic structures. The dome-shaped, muscular diaphragm forms the lower boundary (sometimes called the floor) of the thoracic cavity. See Figure 1 for key anatomical structures of the chest.

The thoracic cavity forms a semi-rigid framework that protects the heart, lungs, great vessels and other structures such as parts of the trachea and esophagus, and the thymus gland. In addition, the structure allows for an airtight bellows mechanism (which will be described in more detail in the next section), creating a vacuum system that expands the lungs during inspiration.

### The thorax is divided into three distinct spaces:

- The centrally located mediastinum
- The right lung cavity
- The left lung cavity

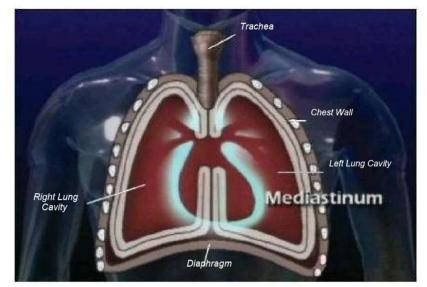

Figure 1. Anatomy Of The Chest

### **The Mediastinum**

The mediastinum is a flexible partition that extends from front to back and top to bottom of the thoracic cavity. The left and right lung (pleural) cavities are lateral to the mediastinum, the sternum is anterior, and the vertebral column is posterior.

The mediastinum contains the heart and pericardium, the thymus gland, part of the esophagus, part of the trachea and a network of nerves and blood vessels.

### The Lungs And Lung Cavities

The cone-shaped, spongy, elastic lungs are suspended from the trachea and fill a substantial portion of the thoracic cavity. The left lung is narrower, longer and smaller than the right (because of the position of the heart toward the left of mid- line); it is divided into two lobes: the upper and lower lobes. The larger right lung is divided into three lobes: upper, middle and lower.

Air is drawn into the thoracic cavity through the upper airway. The trachea divides into two primary bronchi (one bronchus to each lung), which in turn divide many times into smaller and smaller airways that eventually terminate in the alveoli, where gas exchange takes place across the alveolar-capillary membrane.

The boundaries of each airtight lung cavity consist of the chest wall, the diaphragm and the mediastinum. This cavity is lined with a membrane called the parietal pleura. A similar membrane called the pulmonary or visceral pleura covers the surface of each lung.

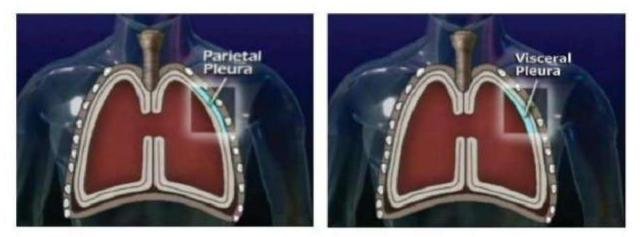

Figure 2. The membrane lining the chest wall (L) and covering the lungs (R)

A thin film of serous lubricating fluid called pleural fluid separates the parietal and visceral pleural surfaces. This fluid allows the moist pleural membranes to adhere to one another while allowing them to slide smoothly over one another as the lung expands and relaxes during inhalation and exhalation. The amount of fluid produced in 24 hours is about 0.3mL/kg of body weight or about 25mL.

The lungs have a natural tendency to collapse or recoil. The adherence of the pleurae keeps the lungs pulled up against the inside of the chest wall, counterbalancing the natural recoil. This tendency for the lungs to pull away from the chest wall results in a subatmospheric, or negative, pressure in the tiny space between the pleurae. Normally, this intrapleural pressure is approximately -8cmH20 during inspiration and 4cmH20 during expiration. This negative pressure keeps the lungs expanded and allows them to move in tandem with the rib cage and diaphragm during inspiration.

# **Respiratory Physiology**

## Normal breathing consists of:

- Ventilation: the mechanical act of moving air into and out of the lungs
- Respiration: gas exchange across the alveolar-capillary membrane

During normal ventilation, air moves in and out of the thoracic cavity through the trachea by the following process (See Figure 2):

**1.** During inspiration, the phrenic nerve stimulates the diaphragm to contract, causing it to move downward. At the same time, the external intercostal muscles may also contract, pulling the chest wall out. Both actions increase the size of the thoracic cavity.

2. Because of the adherence of the pleurae, as the thoracic cavity enlarges, the lungs expand as well.

3. As the volume of the lung increases, the pressure within decreases. (This is according to Boyle's gas law, which states there is an inverse relationship between volume and pressure.) This creates a negative intrapulmonary pressure.

4. Air naturally moves from areas of higher pressure to areas of lower pressure. Thus, air will be drawn into the thoracic cavity through the trachea when intrapulmonary pressure becomes more negative.

5. During exhalation, the muscles of the diaphragm and intercostals relax. The chest wall moves in, and the lung volume decreases through natural elastic recoil.

6. As lung volume decreases, intrapulmonary pressure rises in relation to atmospheric pressure (again, by Boyle's gas law).

- 7. Air now flows from the lung out through the trachea.
- 8. The cycle then repeats approximately 25,920 times a day.

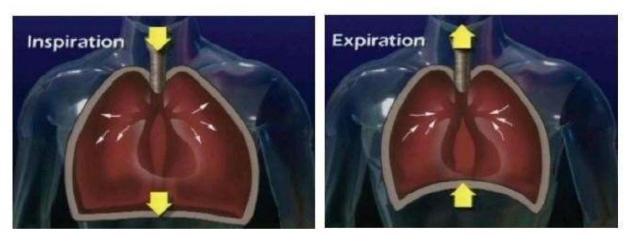

Figure 3. The mechanics of breathing

# Pathophysiology

If air, fluid, or blood enters the tiny space between the parietal and the visceral pleurae, the negative pressure that keeps the pleurae adherent and holds the lungs against the chest wall will be disrupted. The lung's natural tendency to recoil will take over and the lung will collapse. When this occurs, the lung cannot fully expand during inspiration. (See Figure 3). Depending on the patient's underlying pulmonary condition and the degree of disruption in the pleural space, the patient may experience minimal symptoms or significant shortness of breath. In addition the parietal pleurae are highly innervated with sensory nerves, so any change in the pleural space may be very painful as well. Pleuritic pain is character- ized by a sharp, stabbing pain during inspiration as the pleurae move. Patients will involuntarily breathe fast and take shallow breaths to limit the movement of the pleurae and reduce the pain.

Typically, air or fluid must be removed from the pleural space before the lung can fully re-expand and normal breathing can resume. In situations in which the air or fluid accumulation is very small, the patient may be monitored carefully while the body naturally absorbs the air or fluid.

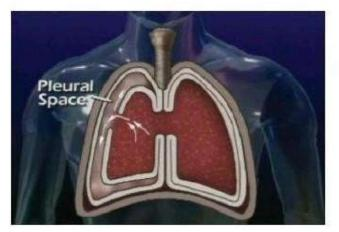

Figure 4. Air in the pleural space

Two common clinical conditions require pleural drainage:

• Rupture of the surface of the lung, such as a bleb, or tracheobronchial tree, allowing air and possibly serous or serosanguineous fluid into the pleural space while the chest wall remains intact

External penetration of the chest wall resulting from surgical intervention or trauma (such as a gunshot wound or stabbing), allowing air and serosanguineous fluid from damaged tissues into the pleural space

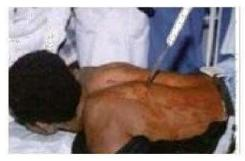

Since trauma typically injures both the chest wall and the lung surface, air can enter the pleural space from the atmosphere (through the opening in the chest wall) or the lung. Bleeding may come from the chest wall or the lung itself.

Figure 5. Stab wound to left hemithorax courtesy trauma.org

#### **Pneumothorax**

Whenever the chest wall is opened or the lung is penetrated, either surgically or through traumatic or iatrogenic injury (such as placement of a central venous catheter), air enters the pleural space and the vacuum (negative pressure) that exists between the pleurae vanishes, allowing the lung to recoil or collapse. This condition of air in the pleural space is called a pneumothorax.

If air enters the pleural space through traumatic penetration of the chest wall by a gunshot wound, stabbing, impalement or other similar trauma, leaving the pleural space open to the atmosphere, the condition is called an open pneumothorax, or a "sucking chest wound." Air can freely move in and out of the pleural space through the hole in the chest wall. As long as the hole in the chest is significantly smaller than the trachea, the patient may be able to tolerate the open pneumotho- rax for some time; however, rapid, definitive treatment is certainly the goal.

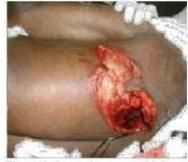

Figure 6. Open chest wound left upper posterior chest, open pneumothorax *courtesy trauma.org* 

If air enters the pleural space through rupture of the lung and visceral pleura (such as barotrauma from mechanical ventilation), but the chest wall remains intact, the condition is called a closed pneumothorax. In this case, air can enter the pleural space but it cannot escape as easily as in an open pneumothorax.

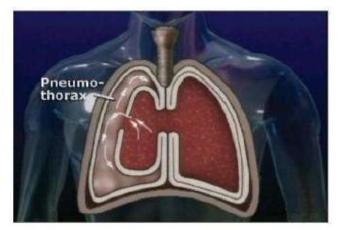

Figure 7. Closed pneumothorax

Occasionally, a patient may experience a pneumothorax for no obvious reason. This condition is called a spontaneous pneumothorax. One theory is that this condition is more common in young men who have had a growth spurt during which skeletal growth exceeds lung growth. This discrepancy results in great tension on the pleurae at the apex of the lung, and a rupture can occur there. A spontaneous pneumothorax can also occur when an emphysematous bleb on the lung surface ruptures. These patients will develop shortness of breath and pleuritic chest pain. If the volume of air in the pleural space is small, the patient may be monitored carefully while the body reabsorbs the air.

Guidelines from the American College of Chest Physicians classify spontaneous pneumothorax into two categories: primary spontaneous pneumothorax, in which there is no evidence of underlying lung disease, and secondary spontaneous pneumothorax, in which there is evidence of underlying lung disease such as chronic obstructive pulmonary disease, lung infections that weaken the lung tissue, and lung cancer. Figure 4 illustrates a pneumothorax and a hemopneumothorax (which will be discussed later).

#### **Tension Pneumothorax**

When air continues to leak into the pleural space and has no means of escape, it will collect and result in a rapid build-up of pressure in the pleural space. This serious condition is called tension pneumothorax. The increasing intrapleural pressure becomes positive, compared to the normal negative intrapleural pressure.

If pressure becomes high enough, the lung can completely collapse and the pressure can then be transmitted to the mediastinum. The mediastinum can be pushed away from the affected side; this shift can compress the great vessels and the heart itself. If this occurs, venous return to the heart will be reduced, resulting in a significantly decreased cardiac output. Blood pressure will drop precipitously. This mediastinal shift is a life-threatening situation; prompt recognition and treatment are essential to avert cardiovascular collapse and death. (See Figure 5).

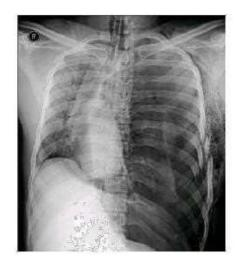

Figure 8. Chest radiograph of left tension pneumothorax. Note how the pressure in the chest pushed the diaphragm down and moves the mediastinum into the right side of the chest. *Courtesy trauma.org* 

Patients receiving positive pressure ventilation (either from a ventilator or manual resuscitation bag) are at particular risk for complications from tension pneumothorax compared with spontaneously breathing patients because air is pushed into the chest under pressure with each breath. Patients with artificial airways are also unable to talk, making it more difficult for them to alert the nurse to changes in their breathing and pleuritic chest pain.

Because a tension pneumothorax can severely compromise both breathing and circulation, careful nursing assessment is essential to detect tension pneumothorax promptly so definitive treatment can be carried out. Signs and symptoms include:

- Increased respiratory rate and effort
- Dyspnea
- Pleuritic chest pain (if the patient is able to communicate)
- \* Decreased movement of the affected side of the chest
- \* Decreased breath sounds on auscultation of the affected side
- Falling blood pressure
- Rising pulse

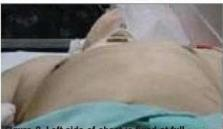

Figure 9. Left side of chest is fixed at full inspiration, characteristic of tension pneumothorax. *Courtesy trauma.org* 

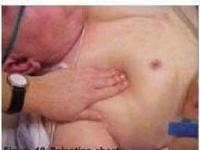

with subcutaneous emphysema. *courtesy trauma.org* 

Textbooks classically describe breath sounds as being absent, which leads many nurses to expect that they will hear nothing on the affected side. In reality, sounds from the unaffected side will be transmitted to the side of the chest with the pneumothorax. Thus, breath sounds will be diminished or distant, not absent. Also look for tracheal deviation away from the affected side (however, an artificial airway will make this harder to identify); cool, mottled skin; and subcutaneous emphysema, a feeling of crackling on palpation of the chest, indicating air has entered the subcutaneous tissues. If the patient is receiving volume controlled, positive-pressure ventilation, the manometer on the ventilator will show higher inspiratory pressures and will be less likely to return to zero or baseline, if PEEP is used at end exhalation. If the patient is being ventilated with a manual resuscitation bag, the bag will become harder and harder to squeeze to deliver a breath.

#### **Hemothorax**

After thoracic surgery or certain chest injuries, blood may collect in the pleural space. This condition is called a hemothorax. A combination of blood and air is called a hemopneumothorax. These conditions typically occur after there has been an opening in the chest wall, either during surgery or a penetrating injury. However, in some cases, blood can accumulate in the pleural space after blunt chest trauma when, for example, sharp ends of fractured ribs lacerate lung tissue (pneumothorax) and blood vessels (hemothorax).

Like pneumothorax, hemothorax disrupts the normal negative intrapleural pressure. This allows normal lung recoil to occur, resulting in some degree of lung collapse, depending on how much blood is in the pleural space. Once the lung has collapsed, it does not re-expand until the blood is evacuated from the pleural space.

Another collection of fluid in the pleural space occurs when there is a disruption of the normal balance between the amount of pleural fluid produced and the amount of fluid absorbed. This is called a pleural effusion. This condition is commonly seen in patients with lung and breast cancer. Empyema (pyothorax) is an accumulation of pus in the pleural space, caused by pneumonia, lung abscess or contamination of the pleural cavity. Chylothorax is the accumulation of lymphatic fluid in the pleural space.

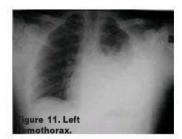

Note the compression of the left lung. *courtesy trauma.org* 

Like pneumothorax and hemothorax, these collections of material in the pleural space disrupt the normal negative intrapleural pressure and interfere with breathing, but none of these fluid collections is likely to result in an accumulation of positive pressure that could threaten the patient the way a tension pneumothorax does. Without continuous transfusion, a patient would likely exsanguinate before enough blood would collect in the pleural space to affect the mediastinum.

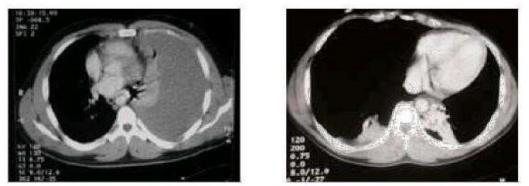

Figure 12. The CT image on the left is a hemothorax. Note the light color of the right hemithorax where the blood is collected and the lack of mediastinal shift. The CT image on the right is a tension pneumothorax. Note the blackness of the left hemithorax where air is trapped under pressure and the shift of the mediastinum to the right side.

courtesy trauma.org

However, blood, fluid, pus, or lymphatic drainage that has accumulated in the pleural space will still cause an inflammatory response and prevent the lung from full expansion during inspiration and should be removed, particularly if the patient is symptomatic with shortness of breath and/or pleuritic chest pain.

#### **Cardiac Tamponade**

Following cardiac surgery or chest trauma, blood can pool in the mediastinalcavity. Blood can collect in the pericardium, externally compressing the heart in a condition called cardiac tamponade. Cardiac tamponade, like tension pneumothorax, is life-threatening if not identified and treated promptly because it reduces the heart's ability to accept venous return, resulting in significantly decreased cardiac output.

An accumulation of blood in the closed mediastinum also provides a medium for bacterial growth, potentially leading to postoperative infection.

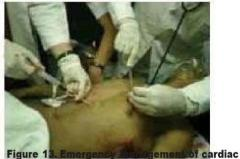

tamponade is a needle pericardiocentesis, usually followed by chest tube placement.

courtesy trauma.org

To reduce the risk of blood accumulation in the mediastinum, at least one, and more commonly, two chest tubes are used to drain the mediastinal cavity to allow blood to leave the chest.

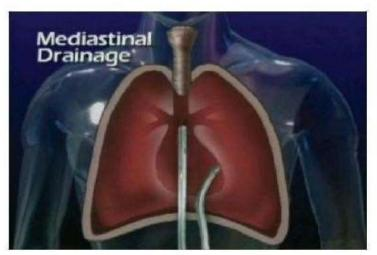

Figure 14. Mediastinal chest tube placement courtesy trauma.org

# **Chest Drainage Systems**

Most patients can tolerate a small amount of air or fluid in the pleural space, depending on whether they have lung disease. If less than ten percent of the pleural space is occupied by air or fluid, the patient will typically have few respiratory symptoms and the body can usually reabsorb it without external drainage.

In some cases, needle drainage will be performed to vent air from the pleural space, or to allow drainage of fluid (typically pleural effusion) from the chest. Other situations will need chest tube drainage. The decision to place a chest tube is based on the patient's underlying pulmonary condition as well as the amount of air or fluid in the pleural space and how the patient got the pneumothorax, hemothorax or pleural effusion.

### The goals of chest tube drainage are to:

- Remove the fluid and/or air as quickly as possible
- \* Prevent drained air and/or fluid from re-entering the chest cavity
- · Re-expand the lungs and restore normal negative intrapleural pressure

A chest tube is typically connected to a chest drain that collects drainage from the pleural space and allows the lung to re-expand. The drain must be designed so that it prevents air or fluid drainage from being pulled back into the chest when negative pressure is restored in the intrapleural space.

The same type of drain is used to collect blood from the mediastinum to reduce the risk of cardiac tamponade following cardiac surgery or chest trauma. However, during mediastinal drainage, negative pressure within the chest is not as sig- nificant a factor as it is during pleural drainage.

#### All chest drainage systems have some common components:

- \* A chest tube inserted into the pleural cavity or mediastinal cavity to allow air and/or fluid to leave the chest
- \* A six-foot length of flexible patient tubing that connects the chest tube to the chest drain system
- A drainage system that usually is made up of three compartments: (1) a collection chamber that collects fluid drainage and allows measurement of drainage volume, (2) a one-way water seal chamber or mechanical valve that lets air leave the chest and prevents outside air from getting in, (3) a suction control chamber or mechanical valve that limits the amount of negative pressure that is transmitted to the chest; this feature allows the safe use of suction to facilitate quicker evacuation of air and/or fluid.

Early chest drainage systems were made up of a set of one, two or three glass or plastic bottles. Sixteen pieces and 17 connections were required to set up a three-bottle system properly. Today, most chest drain systems are self-contained units made of molded plastic. The principles are the same regardless of the type of system used.

#### **Chest Tubes**

A chest tube (sometimes called a thoracic catheter) is generally about 20 inches long, with four to six eyelets that act as drainage holes on the patient (distal) end and an opening for connection to the chest drainage system on the proximal end, outside the body. A radiopaque line is added to the length of the tube so it can be seen more easily on a chest x-ray. Most manufacturers include a break in this radiopaque line to indicate the location of the eyelet closest to the skin, so that on the x-ray, it will be easy to determine the position of the most proximal opening so the tube can be repositioned if it is not fully inside the chest.

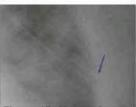

Figure 15. Chest tube eyelet, indicated by blue arrow, outside the pleural space.

courtesy trauma.org

#### There are two basic types of chest tubes:

- Thoracotomy chest tube, a flexible straight or right-angle tube designed for insertion through a small incision in the chest, typically after a surgical procedure. Although some doctors prefer silicone, most chest tubes are made of transparent medical-grade PVC (polyvinyl chloride). Right-angle catheters are used most often for mediastinal drainage.
- Trocar chest tube, in which the chest tube is packaged with a removable, pointed and rigid stylet. This stylet allows the chest tube to be placed in the chest through a puncture made by the trocar the physician uses considerable force to push the stylet and chest tube through the chest wall and soft tissue and on into the pleural space. The trocar is then removed, leaving the chest tube in place. This technique is more commonly used in emergency rooms and other areas outside the operating room, in which chest tubes may need to be placed quickly in non-surgical patients. These chest tubes may have only two or three eyelets for drainage.

The diameter of the chest tube selected depends on the size of the patient, the type of drainage (air and/or fluid), and the expected duration of drainage. Typical chest tube diameters are:

- \* 8 to 12 French Infantsandyoung children Children and
- 16 to 20 French
  24 to 32 French
  children children an young adultsMost
  adults
- · 36 to 40 French Large adults

However, with the advent of minimally invasive cardiothoracic surgical techniques, smaller chest tubes are more com- monplace.

One of the most recent developments in chest drainage is the FDA's approval of closed wound drains for postoperative drainage in cardiothoracic surgical patients. You'll know right away that a wound drain is being used if the catheter is attached to a reservoir bulb for drainage – the same type of reservoir bulb used for abdominal wounds, for example — and not connected to a chest drain.

A traditional chest tube is a hollow catheter with a single lumen. One type of wound drain has a configuration that changes three times from the patient tip to the proximal end that attaches to the drainage system. The distal end has a multi-lumen, four-chan- nel design. If you look at the lumen at the distal tip of the tube, you'll see a "t" — a PVC core divides the catheter into four separate sections for drainage.

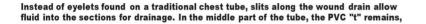



wound drain (L) with chest tube (R).

but the outside of the tube is closed. This section provides the change-over from the open multi-lumen catheter to the third part of the tube that connects to a drainage device — a single-lumen catheter.

Three main variables affect how well blood and fluid leave the chest through a chest tube: the length of the tube, the amount of negative pressure (suction) applied, and the inner diameter of the tube. A tube's ability to evacuate the chest depends on the smallest or most restrictive part of the tube. The middle part of the three-part drain is most restrictive, whereas a traditional drain's flow rate through a single lumen is constant through the length of the tube. A tube's stated size is determined by its outer diameter, not the flow area inside. When the inner diameter is factored in, the 20 Fr chest tube allows for slightly greater flow than the 24 Fr three-part wound drain, and more than 2½ times the flow of a 19 Fr wound drain. Thus, a surgeon who might be using a 24 Fr wound drain to achieve better drainage can instead use a smaller chest tube that will disturb less tissue.

Constant suction level	Variable suction level
Consistent flow rate	Variable flow rate as suction changes
Drainage occurs as long as drain is below	Drainage stops if reservoir fills (100cc)
the chest	regardless of drain position
Will work even if clinician does not actively maintain drain	Clinician-dependent for proper use
Can be used for all cardiothoracic patients	Cannot be used if patient has an air leak
Remains a closed system throughout use	Must be opened periodically to discard drainage

Table 1. Characteristics of Chest Drains and Wound Drains

# **Patient Tubing**

A six-foot tube connects the chest tube to the collection chamber of the chest drainage system. The length of this tubing allows the patient to turn and move in bed and to walk without tension on the chest tube. It also minimizes the chance that a deep breath could draw any drainage back up into the chest. Sometimes two chest tubes are attached to a single patient tube and chest drainage system with a Y-connector.

# **Reusable Chest Drainage Systems**

The first chest drainage systems were made up of a series of one to three interconnected reusable glass bottles. Although one-piece molded plastic drainage units have largely replaced these systems today, the principles on which the bottle systems were based hold true for today's integrated chest drainage systems.

### **One-Bottle Chest Drainage System**

The simplest way to drain the chest is to set up a single bottle with a tube submerged to a depth of 2 centimeters under water as illustrated in Figure 17. One short tube leads out of the bottle through the plug at the top, allowing air to vent to the atmosphere. The submerged tube is connected to the patient tubing. Placing the distal end of the tube under water creates a water seal, the most important element in a pleural drainage system. The water seal provides a low-resistance, one-way valve that allows air to leave the chest while preventing atmospheric air from being pulled into the chest during breathing.

Positive pressure exceeding +2cmH2O will push air down the tube. The air will bubble through the water and leave the chest drain system through the atmospheric vent.

If the tube that is submerged in the water is marked, indicating each centimeter on the tube, the water seal becomes a manometer that can measure intrapleural pressures. Pressure changes in the pleural space that occur with breathing will be seen as fluctuations in the level of the water within the tube.

These fluctuations, called "tidalling," may be as great as 5 to 10 cmH2O with normal spontaneous breathing. The water level will go up (more negative) during inspiration, and go down (return to baseline) during exhalation. If the patient is receiving positive pressure ventilation, the water level will go down (more positive) during inspiration, and go back up (return to baseline) during exhalation, reflecting the higher positive pressure in the chest with mechanical ventilation.

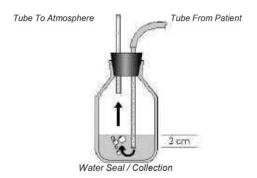

Figure 17. One bottle chest drain system

The one-bottle setup is a combination water seal and fluid collection bottle. As fluids drain from the chest into the bottle, the level of the initial sterile fluid combined with drainage will rise. Thus, the submerged tube will be deeper than 2 centimeters. The higher the fluid level, the more pressure it takes to push air through the fluid as it leaves the chest. Theoretically, the problem could be solved by emptying some of the drainage from the

bottle or pulling the tube further out of the top of the bottle in an effort to maintain the 2cmH2O water seal level. However, in practice, if fluid drainage is expected, another bottle is added to collect drainage independent of the water seal. This creates a two-bottle chest drainage system.

## **Two-Bottle Chest Drainage System**

In a two-bottle chest drainage system, fluid drains from the chest into a dedicated collection bottle. Air from the pleural space, continuing through the tubing that connects the two bottles, bubbles through the water seal and exits to the atmosphere, as illustrated in Figure 7.

If the collection bottle has volume markings, the amount and rate of fluid drainage can be measured and monitored. More importantly, adding a separate collection bottle allows the water seal to remain at an undisturbed, fixed level, allowing air to leave the pleural space through a system with low resistance to air flow, regardless of the amount of fluid drainage.

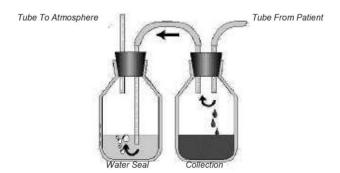

Figure 18. Two bottle chest drain system

Both the one and two-bottle chest drainage systems rely on gravity to create a pressure gradient by which air and fluid leave the chest. Keeping the drainage system below the level of the patient's chest enhances gravity drainage; addition- al pressure is created when the patient exhales or coughs. However, if the patient has a large air leak into the pleural space, gravity drainage may not be sufficient to evacuate the chest, and suction may be required. This also means the addition of a third bottle to the system — a suction control bottle.

#### **Three-Bottle Chest Drainage System**

When suction is required to increase the pressure difference between the pleural space and the drainage system, it is important to accurately regulate suction levels to avoid patient injury. If suction pressure is too high, complications can occur such as hematoma formation at the distal end of the catheter and tissue invagination into the catheter eyelets.

A third bottle added to the chest drainage system will limit the amount of negative pressure that can be transmitted to the patient's chest. A suction control bottle has three tubes

- 1. A long tube positioned so that the upper end is open to the atmosphere through the plug in the top of the bottle while the lower end is submerged under water, usually to a depth of 20 centimeters.
- 2. A short tube connected to the water seal bottle.

3. A tube that connects the bottle to the suction source, which can be either a portable pump or a wall vacuum regulator.

When the three bottle set-up is used as illustrated in Figure 8, the maximum level of negative pressure that can be transmitted to the patient's chest directly corresponds to the depth of submersion of the tube in the suction control bottle. If the tube is under 20 centimeters of water, the maximum suction level the patient can be subjected to is -20cmH2O.

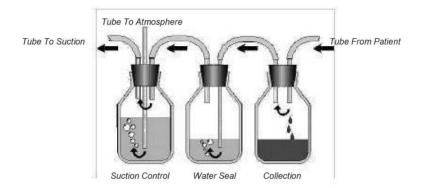

Figure 19. Three bottle chest drain system

### **Suction Control Bottle**

If the system is not connected to a vacuum source, the fluid in the suction control bottle's atmospheric vent tube will be at the same level as the fluid in that bottle and there will be no bubbling. If the system is connected to a vacuum source set at the same setting as the water level in the suction control bottle

20cmH2O, for example), the water in the atmos- pheric vent tube will be pulled down 20 centimeters below the surface of the water in the bottle, there will be no bub- bling, and the pressure in all three bottles will be -20cmH20

When the vacuum source is set at a level higher than the water level in the suction control bottle, the controlled maxi- mum suction imposed on the patient is achieved when fluid is no longer present in the atmospheric vent tube and bub- bling occurs in the bottle. Air is drawn in through the atmospheric vent. The air bubbles out the bottom of the submerged tube, and then is evacuated from the system through the vacuum source. The key is that the depth of submersion of the tube in the suction control bottle determines the amount of suction imposed on the patient.

#### **Drawbacks of the Three-Bottle System**

Three-bottle reusable systems have many clinical drawbacks. It takes a lot of time to set them up, and because of all the connections, the potential for error or contamination of the sterile system is high. It can be expensive for the hospital to clean, sterilize and track the processing of the system and all of its pieces. Since there are no valves to vent positive and negative pressure build-up, the patient does not have the advantages of the safety advances made in disposable chest drainage systems over the past twenty years. These problems are solved with the one-piece, integrated disposable chest drain system.

# **Disposable Chest Drainage Systems**

The first one-piece, disposable three-chamber chest drainage unit was introduced in 1967. Today's chest drainage systems are compact, sterile, and disposable. They offer many safety features, diagnostic capabilities and conveniences not found in the traditional three bottle chest drain system. Figure 9 shows a schematic illustration of the one-piece chest drain system.

The chambers of these one-piece disposable units correspond to the bottles in the three bottle system. Most one-piece disposable systems include:

- A collection chamber into which fluids drain and volume and rate of drainage can be measured
- A water seal chamber that uses sterile fluid or a mechanical one-way valve to allow air to leave the patient and prevent air from entering the patient's chest through the chest tube
- A suction control chamber that uses either sterile fluid or a mechanical device to control and limit the level of suction imposed on the patient.

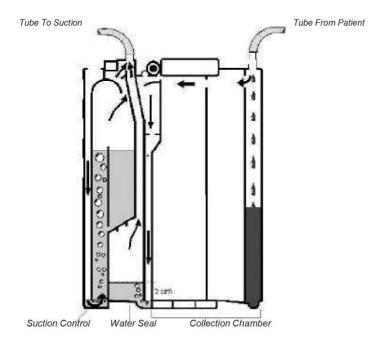

Figure 20. Conventional three-chambered disposable chest drain system

# **Collection Chamber**

An easy-to-read, well-calibrated collection chamber permits the nurse to record the amount of fluid collecting in this chamber. Most drains allow the nurse to draw a line indicating the level of drainage and write the time on the front of the chamber. This allows all clinicians to assess the rate of fluid drainage from the chest.

### Water Seal Chamber

The water seal chamber is connected to the collection chamber and provides the protection of the one-way valve discussed earlier. The water seal in most disposable drainage units is formed with an asymmetric U-tube rather than a narrow tube submerged underwater as in the traditional bottle systems. The narrow arm (closest to the collection chamber) is equivalent to the tube; the larger arm serves as the water reservoir. When the fluid reservoir is filled to 2 centimeters above the seal in the U-tube, it has the same effect as submerging the tube in the bottle system 2 centimeters below the surface of the water.

In addition to providing the one-way valve, a U-tube design can also be used to measure pressure. When pressures on both sides of the U-tube are equal, the water level is equal in both arms. However, if the pressures on each arm differ, fluid moves away from the side of higher pressure toward the side with lower pressure. If the water seal column on the front of the chest drain is calibrated with markings, the fluid movement acts as a water manometer for measuring intrapleural pressure, providing additional assessment data for the clinician.

Some units have an anti-siphoning float valve in the water seal fluid column that prevents the water from being siphoned out of the water seal chamber and into the collection chamber during situations that create high negative pressures, such as chest tube stripping.

The original design of the float valve at the top of this chamber permitted uncontrolled vacuum levels to accumulate in the patient's chest with each subsequent stripping of the patient tube (see discussion on chest tube stripping on page 24, as this practice is no longer recommended for routine care of patients with chest tubes). To eliminate this pressure accumulation, manufacturers have also added manual high negative pressure relief valves to chest drain systems that allow filtered atmospheric air to enter the system to prevent any accumulation of negative pressure in the patient. However, with manual devices, the clinician must recognize the condition of high negativity, evidenced by the rise in the water level in the water seal, and depress the relief valve to remedy the situation.

In 1983, automatic high negative pressure protection was introduced. Many systems now employ a float ball design at the top of the water seal chamber with a notch that allows fluid to pass through it. A compartment above the ball holds the water that fills the water seal chamber. Thus, no water spills into the collection chamber, and no water is lost, so the one-way valve protection is not put at risk during conditions of high negative intrapleural pressure. The speed at which disposable systems release accumulating negative pressure varies, depending on the manufacturer and a particular drain's design.

Dry Seal Chest Drains

Some chest drains use a mechanical one-way valve in place of a conventional water seal. The mechanical one-way valve allows air to escape from the chest and prevents air from entering the chest. An advantage of a mechanical one-way valve is that it does not require water to operate and it is not position-sensitive the way a water-filled chamber is. A dry seal drain protects from air entering the patient's chest if a drain is knocked over.

A drawback to any mechanical one-way valve is that it does not provide the same level of patient assessment information as a conventional water seal; for example, the clinician cannot see changes in the water level reflecting pressure

changes in the chest. For optional air leak detection, a separate air leak monitor can be filled with water. A vacuum indicator on the face of the drain provides visual evidence of negative pressure (vacuum) inside the collection chamber.

### **Suction Control Chamber**

The suction control chamber is another safety device that protects the patient from excess suction pressure in the pleural cavity or mediastinum. Suction control mechanisms in one-piece drains are either "wet" or "dry."

"Wet" suction control systems regulate suction pressure transmitted to the chest by the height of a column of water in the suction control chamber. Like the water seal chamber, the wet suction chamber is an asymmetric U-tube manometer. The narrow arm is the atmospheric vent and the large arm is the reservoir. The amount of negative pressure that is transmitted to the patient's chest is determined by the height of water in this chamber, not the level of vacuum set on the wall (or source) regulator.

"Dry" suction control systems regulate suction pressure mechanically rather than with a column of water. Some dry suction systems use a screw-type valve that varies the size of the opening to the vacuum source, thereby limiting the amount of negative pressure that can be transmitted to the chest. These valves narrow the opening of the chest drain in order to adjust the level of negative pressure; therefore, the total amount of air that can flow out of the chest drain is also limited. Thus, this type of dry suction control mechanism is impractical for patients with significant pleural air leaks.

Two manufacturers use a calibrated, spring-loaded, self-regulating mechanism that allows suction levels to be adjusted with the simple turn of a dial to the desired level of suction, in place of water. These systems are capable of handling large volumes of airflow and can also compensate for changes in patient air leaks or fluctuations in the source vacuum while maintaining a consistent level of negative pressure in the patient's chest. The screw-type valves cannot compensate for these changes.



desired suction level

Dry suction control mechanisms are quieter and often easier to set up than wet units. But because the dry unit is silent it is not as obvious that the unit is working properly without

careful examination of the front of the drain. The sound of bubbling in wet units provides feedback that the system is working. Proper set-up and monitoring is covered in the next section.

If the tubing leaving the drain from the suction source becomes obstructed or if the source vacuum fails, and the patient has an active air leak from the pleural space, positive pressure could build up in the pleural cavity, significantly impairing breathing. This situation could even lead to a tension pneumothorax. To safeguard against this potentially life-threatening complication, most chest drain systems have a positive pressure relief valve (PPRV) that vents accumulated pressure greater than 2cmH2O (the depth of the water seal).

## **Double Collection Chest Drains**

Double collection chest drains are designed to be connected to two chest tubes. The drain consists of two collection chambers: a major chamber and a minor chamber. This type of drain is rarely used for chest tubes on both sides of the chest at the same time; rather, the tubes are on the same side of the chest. Typically, this drain is used when one tube is placed high in the chest to evacuate air, and one tube is placed low in the chest to drain fluid on the same side. Since the lower tube is likely to drain both fluid and air, it is connected to the major collection chamber. Since the upper tube will mostly evacuate air, it is connected to the minor collection chamber.

Double units may also be used in cardiovascular surgery when the surgeon wants to monitor drainage from two mediastinal tube locations separately. The tube(s) placed below the heart are connected to the major chamber and the tube(s) above the heart are connected to the minor chamber. Or, if a pleural tube is required because the parietal pleura was entered during cardiac surgery (particularly if the internal mammary artery is used for a bypass), the pleural tube can be connected to the minor chamber since it is placed to evacuate air. The mediastinal tubes, draining fluid, are then connected to the major chamber.

## Infant Chest Drainage Systems

The most prominent feature of infant chest drainage units is the smaller collection chamber that holds less drainage than an adult unit. The patient tubing may have a narrower inner diameter compared with adult drains and usually has smaller connectors to connect the patient tubing to the smaller chest tubes used for infants.

## **Closed Wound Reservoirs**

Closed wound drainage systems were originally designed to remove fluid from closed surgical sites; now they are being used for cardiothoracic surgical patients. Bulb suction reservoirs connect to the wound drain and create suction to evacuate fluid. It must be a completely closed system; any venting to the atmosphere will disrupt the system's selfgenerated suction. In a cardiothoracic patient, a closed system with no vent presents the potential for a catastrophic complication: tension pneumothorax. Chest drains vent to the atmosphere and have positive pressure relief valves for safety, wound drains do not. They can only be used after the lung is expanded and air leaks have sealed. However, not all air leaks are immediately apparent, particularly when there is no water seal or air leak indicator. Whenever an air leak is present, a drainage catheter must be attached to an appropriate pleural drainage system to prevent tension pneumothorax.

To use a bulb reservoir system, the reservoir is first "activated," creating unmeasured, unregulated suction that is transmitted to the surgical site. When a bulb reservoir is initially compressed and attached to a wound drain, it generates approximately - 120cmH2O suction — far more than the carefully regulated -20cmH2O vacuum levels generated by a chest drain attached to a thoracic catheter. As the reservoir fills, tissues are exposed to varying levels of decreasing suction, and the bedside clinician has no way of knowing the level of suction being applied to the pericardial space or pleural cavity. As the reservoir fills, less negative pressure is present to draw fluid into the reservoir by suction, thus the flow rate of fluid and air leaving the chest will drop.

If the drain fills (100cc) and is not emptied immediately, the pressures between the surgical site and the reservoir will equalize. Since a pressure gradient between the patient and any drain (reservoir) is necessary for drainage, when pressures equalize, drainage stops. Thus, unlike a chest drainage system described above, a bulb reservoir system requires regular maintenance by the nurse to preserve patency. It must be emptied to maintain suction and keep drainage flow-ing. If pericardial drainage stops, the patient is at risk for cardiac tamponade. Table 1 compares the characteristics of a chest drain and a wound drain (reservoir) system.

# Setting Up A Chest Drain System

Setting up a chest drainage system involves inserting the chest tube, setting up the drainage unit, making the proper con- nections and applying suction, as prescribed.

#### Thoracostomy

The procedure for inserting a chest tube is called a thoracostomy. The precise location of the chest tube depends on whether the tube is to drain air, fluid or both. There is a difference of opinion among surgeons as to whether the incision should be made in the mid-axillary line or the midclavicular line. Those who avoid placing tubes in the midclavicular line do so because the pectoralis muscle is often very developed and difficult to penetrate, and to avoid a scar in such a prominent location on the front of the chest. These surgeons place the tube in the mid-axillary line and direct the distal end of the chest tube to the anterior location.

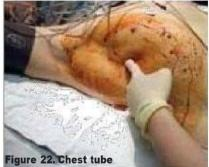

- insertion site in the R midaxillary line *courtesy trauma.org*
- For most pneumothorax cases, the end of the tube is directed anterior and superior in the pleural space near the apex of the lung. Typically, this will be at the level of the second or third intercostal space.
- To drain a hemothorax or pleural effusion, the chest tube is directed inferior and posterior in the pleural space since gravity will pull fluid toward the base of the lung in a patient who is upright or in semi-Fowler's position. Again, the tube is placed in the mid-axillary line at about the seventh or eighth intercostal space.

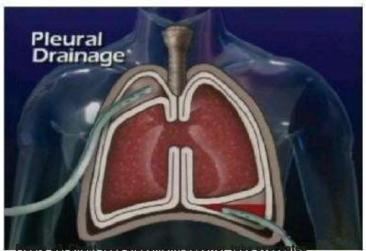

air, inferior tube drains fluid

Frequently, two or more chest tubes are used, positioned at different locations within the pleural space to facilitate removal of all air and fluid. Figure 10 illustrates locations for chest tube placement.

When a chest tube is placed at the end of a surgical procedure, the open end of the chest tube is passed from the inside of the chest wall out through a small incision, leaving the end of the tube with eyelets for drainage strategically positioned within the chest for optimal drainage. A tight fit through the intercostal muscles is preferred to minimize bleeding and to achieve an airtight thoracic cavity closure.

In emergency situations, such as with spontaneous or traumatic pneumothorax, the chest tube is inserted directly through the skin and chest wall into the pleural space.

**Steps for Chest Tube Insertion and Drain Setup** 

(The order of steps may be changed based on the patient's condition and the preferences of the clinician inserting the chest tube.)

1. Get the chest drain from storage; the chest tube (if not included in the insertion kit); and the chest tube insertion kit (or thoracostomy tray). A kit may contain a syringe for local anesthetic, a skin antiseptic, sterile gloves, scalpels, hemostat(s), sutures and dressing material. The contents of the thoracostomy tray are determined by the facility. Check whether a local anesthetic such as lidocaine is in the kit or tray, or if unit stock is used instead.

# 2. Assure that the patient understands the procedure about to be done. Check that a consent form is completed and on the chart.

- 3. Check to see that the insertion site is marked, as required by the Joint Commission's Universal Protocol for Preventing Wrong Site, Wrong Procedure, Wrong Person Surgery, according to hospital policy. If a chest x-ray is on the wall, two people should check to make sure the film is properly positioned on the view box, to verify the right and left sides of the image.
- 4. Set up the chest drain according to the manufacturer's instructions for use. This may include adding water to the water seal chamber or air leak indicator and the suction control chamber.
- 5. As long as the procedure is not an emergency, requiring short cuts to save a patient's life, medicate the patient or begin procedural sedation (with proper orders or by protocol).
- 6. After the skin is cleaned and the local anesthetic injected, a small skin incision is made over the rib below the selected intercostal space. Dissection with a hemostat is carried out through the superior intercostal muscles and then into the pleural space. The catheter will then be inserted through this tract. (When a trocar is used, a puncture ismade through the intercostal muscles with the trocar stylet instead of using tissue dissection).
- 7. Once the chest tube is placed, it will be sutured in place. The chest tube is typically clamped to prevent air from entering the chest until the tube

is secured to the chest and connected to the chest drain system.

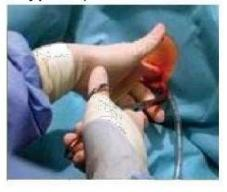

Figure 24. Inserting chest tube with clamp. *courtesy trauma.org* 

- 8. The open end of the chest tube is then attached to the stepped con- nector on the end of the patient tubing attached to the collection cham- ber of the chest drainage system.
- 9. The insertion site is covered with a sterile occlusive dressing. Pads designed as tracheostomy dressings with the slit in the middle are ideal for positioning around the chest tube itself. The British Thoracic Society's guidelines recommend using a transparent dressing to allow direct visualization of the insertion site and to reduce the risk of limited movement a bulky dressing can cause.

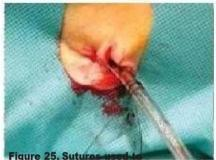

secure the tube to the chest wall. *courtesy trauma.org* 

10. Place the chest drain below the patient's chest, either by hanging it on the bed frame or by using a floor stand and placing it on the floor.

11. If suction is ordered, attach the suction tubing from the chest drain to a vacuum source (typically a wall vacuum regulator). Use connecting tubing if needed. If a wet suction control system is used, slowly increase source vacuum (suction) until constant gentle bubbling occurs in the suction control chamber. For dry suction control units, set the dial to the prescribed level of suction, and increase source vacuum until the indicator — a small bellows or float — appears in the indicator window and the vacuum source is set at least -80mmHg.

12. Confirm that a chest x-ray has been ordered to check the position of the chest tube and to evaluate resolution of the pneumothorax or fluid removal.

# **Caring For Patients Requiring Chest Drainage**

After chest drainage has been initiated, the nurse should perform regular patient assessments. The frequency will depend on the reason chest drainage is required, the patient's condition and any comorbidities present such as underlying lung disease.

### Respirations

Note the rate, regularity, depth and ease of respirations. Listen for changes in breath sounds, paying particular attention to the symmetry of sounds. If breath sounds are asymmetrical, double check the chest drainage system to assure it is patent and working properly. Diminished breath sounds on the affected side may indicate re-accumulation of air or fluid in the pleural space.

Every hour or two, have the patient take in deep breaths and cough. Explain that this helps keep the lungs expanded and makes breathing easier.

Be sure to teach splinting of the thoracic incision if you are caring for a postoperative patient. When the patient coughs, have him or her place a pillow over the incision and squeeze or hug the pillow close to the chest wall during coughing.

#### Knowledge Level

Continually assess the patient's understanding of the use of the chest tube and the postoperative regimen of care. If your institution provides a patient version of a clinical pathway for bypass surgery, for example, review it with the patient regularly.

#### **Pain Control**

Since the parietal pleura is innervated by intercostal nerves and is very sensitive to pain, regular pain assessments are critical to successful care of the patient requiring chest drainage. Failure to adequately manage incision pain or pleural pain can lead to hypoventilation, putting the patient at much higher risk for complications such as atelectasis and pneumonia. Also be aware of the risk of hypoventilation associated with opioid analgesics and patient-controlled analgesia.

#### Vital Signs

Monitor vital signs regularly. If the patient has mediastinal chest tubes, be sure to listen to the quality of heart tones. Muffled or distant heart tones are one sign of cardiac tamponade.

**Patient Position / Movement** 

Research shows that patients who get out of bed and walk around postoperatively will have fewer complications and shorter lengths of stay. According to the American Hospital Association, in 2010, the average cost of a patient day in an acute care hospital was \$2289.87. Even reducing length of stay by one-half day is a significant amount of money.

Unfortunately, many patients who need chest drainage are tethered to wall vacuum because it has been assumed that pulling air and fluid out of the chest rather than using gravity drainage will hasten recovery. In recent years, however, this practice has been examined to see if, indeed, suction is required.

One research study examined pulmonary resection patients and compared continuous suction to discontinuing suction for gravity drainage on postop day 2. In the gravity drainage water seal group, 67% of air leaks resolved one day after wall vacuum was discontinued. In patients who had continuous suction, only 7% of air leaks resolved by postop day 3.

A subsequent study compared patients after pulmonary wedge resection. This time, all patients were connected to wall vacuum in the operating room to re-expand the lung at the end of the case, then vacuum was disconnected for transport to the PACU. There, patients were randomized to resume vacuum or to stay on gravity water seal drainage — two days earlier than in the previous study.

The researchers found that the duration of air leaks in the gravity water seal group was about one-half the time of the wall vacuum group. Since many argue that suction is critical for apposition of the pleurae postoperatively, these researchers initially used suction on all patients in the operating room. These researchers note that on inspection, bubbling is more vigorous in the water seal chamber when the chest drain is connected to wall vacuum, indicating a greater flow of air out of the lung. By switching to gravity drainage, airflow is reduced which allows the lung suture line to be more closely approximated, and speeds healing. They state that routinely using wall vacuum postoperatively is counter productive.

If a chest drain is disconnected from suction, be sure the tube is open to the air. Disconnect the extension tubing used to reach the vacuum source. Do not clamp this tube. If there is a stopcock on the tubing, it should be in the open position.

Any drain should be kept below the level of the chest tube to facilitate gravity drainage. Most drains have a carry handle that allows the patient to carry the drain while walking. One manufacturer makes a holder for drains that attaches to the bottom of an IV pole. The drain simply slips into the holder and is automatically held in the proper position.

While the patient is in bed, drainage will be facilitated by changing the patient's position regularly and placing him or her in high- or semi-Fowler's position to help with gravity drainage of pleural fluid. Tubing should be coiled on the bed and then fall in a straight line to the collection chamber of the chest drain. Avoid dependent loops in the patient tubing since they can impede drainage from the chest.

The chest tube should not be clamped during patient movement, ambulation, or during trips to other parts of the hospital. Clamping the chest tube blocks drainage, which could result in a tension pneumothorax or cardiac tamponade. Clamp chest tubes only to:

- Simulate chest tube removal (to assess patient's tolerance)
- Replace a drain
- Connect or disconnect an in-line autotransfusion bag

Locate an air leak

#### Chest Tube Site / Dressing

Regularly assess the chest tube insertion site. Check to see that the dressing is dry and intact, and palpate around the dressing and the insertion site for subcutaneous emphysema that could indicate air escaping from the pleural space and into the subcutaneous tissues.

If subcutaneous emphysema is present, take down the dressing and carefully inspect the site where the chest tube leaves the chest wall. Look for any evidence drainage eyelets may have pulled out of the pleural space, such as broken sutures. Tube movement can allow air to enter the subcutaneous tissue. If eyelets are visible, the chest tube will need to be repositioned. If no eyelets are visible, re-dress the site. In both cases, notify the physician.

If the dressing is soiled with drainage, change it as necessary. Otherwise, leave the dressing in place and do not change it regularly unless required by hospital policy. There are no research data guiding the decision whether to use petrolatum gauze underneath the dry sterile dressing.

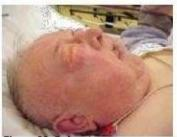

Figure 26. Subcutaneous emphysema related to chest drainage can also dissect through fascial planes and into the face. *courtesy trauma.org* 

A semi-conscious or agitated patient may pull the tube out of the chest. If the patient had an air leak from the chest tube, indicated by bubbling in the water seal chamber, cover the site with a sterile dressing. Tape it on only three sides, allowing air to escape through the fourth side, preventing air accumulation and the risk of tension pneumothorax. Stay with the patient while a colleague calls the physician STAT and gets the equipment so a new tube can be placed. If there was no air leak evident at your last assessment, apply a sterile occlusive dressing and monitor the patient carefully for any signs of respiratory distress. Notify the physician, who will typically order a chest x-ray to see if the lung is expanded and if the patient needs to have a chest tube inserted.

#### Tubing

Regularly inspect the drainage tubing for leaks, kinks, fluid-filled dependent loops, or compression or occlusion and trace the tubing from the chest wall to the collection chamber of the chest drain.

Check tubing connections any time a patient returns from a trip off the nursing unit, for example, after going to the radiology department. If the tubing comes apart, clean the ends with an alcohol wipe and reconnect them. Ask the patient to cough a few times to push any residual air out of the pleural space.

Research has shown that chest tube manipulation (stripping or milking) does not enhance bloody drainage from the chest (see Suggested Readings). A current Cochrane review states there is not enough evidence to support the practice. Blood that comes in contact with the pleurae or pericardium becomes defibrinogenated and should not clot; that's why this shed blood can be used for autotransfusion. Furthermore, research shows that stripping chest tubes can generate pressures as high as -400cmH20, which can suck lung tissue into the drainage eyelets in the end of the chest tube. Remember, typ- ical suction pressure is -20cmH20.

Tube manipulation should be limited to situations in which patients are receiving medication or blood products that will enhance clotting, or when a blood clot or tissue fragment is visible in the tube and poses the risk of tube occlusion. Use gentle techniques, such as squeezing hand over hand along the tubing and releasing the tubing between each squeeze. Alternatively, small sections of tubing can be fan-folded and squeezed together, then released. Begin at the patient and work down the tubing to the chest drain. Be particularly careful in patients with fragile lung tissue such as in emphysema. The automatic high negative pressure relief valve on many chest drains will help protect the patient from exposure to high negative pressures caused by vigorous manipulation of the chest drainage tubing. However, there is no evidence that supports routine tubing manipulations.

### **Drainage Fluid**

Depending on hospital policy, samples of drainage fluid may be taken by inserting a needle (20 gauge or smaller) attached to a syringe directly into the patient drainage tube. Alternatively, on selected chest drain models, samples can be taken directly from the luer-lock needleless access port located on the patient tube.

Regularly monitor the volume, rate, color and characteristics of the collected drainage. Mark the level, time and date on the face of the collection chamber at regular intervals. The frequency will be determined by the reason the patient has the chest tube and the volume and rate of drainage. Most one-piece chest drainage units are designed with a write-on surface; the calibrations of the drainage measurements will vary by manufacturer and type of drain (adult or pediatric/infant).



Drainage volume from bleeding is usually relatively small. Over 100mL/hour drainage sample from the patient postoperatively is considered excessive drainage; even bleeding tube after chest trauma is seldom more than 200 to 300 mL/hr. If drainage is greater, the patient will likely have

an exploratory thoracotomy. After cardiac surgery, mediastinal drainage is usually less than 300mL in the first hour, less than 250mL in the second hour, and less than 150mL/hr after that. Always monitor the patient for the unexpected situation in which there is significant postoperative bleeding that may require immediate intervention and an urgent trip to the operating room.

Be aware that bloody drainage can collect in the pleural space until the patient moves into a more favorable position for gravity drainage. If you suddenly see increased drainage, particularly after position change, check the color of the drainage. If it's dark, it is old drainage; fresh drainage will be more red in color. This type of drainage typically lasts for a few minutes.

#### Water Seal

Check periodically to see that the water seal is filled to the appropriate level, and that the water level moves as the patient breathes (tidalling). If there is no tidalling, it could mean that:

- The tubing is kinked
- The tubing is clamped
- .
- The patient is lying on the tubing



with air leak meter

- There is a dependent, fluid-filled loop in the tubing
- · Lung tissue or adhesions are blocking the catheter eyelets
- No more air is leaking into the pleural space and the lung has re-expanded

When you first apply suction, there should be a little bubbling in the water seal (or the air leak monitor in a dry seal 7chest drain system) as air is pulled through the chamber from the collection chamber. If no other air enters, the bubbling should soon stop. If bubbling continues, it means air is entering the system. If an air leak is not expected from your patient assessment, there may be a leak in the system – somewhere between the chest tube and the drain itself. To locate the leak, clamp the tubing with a special tubing clamp or rubber-tipped (booted) hemostat. Start by clamping the chest tube where it leaves the chest, and work your way down to the collection chamber. Leave the clamp in place no longer than ten seconds while you glance at the water seal chamber. Once the clamp is placed between the air leak and the water seal, the bubbling should stop.

## Proceed as follows:

1. Clamp the tube where it leaves the dressing. If the bubbling stops, the leak is likely from the lung/pleural space. However, the tube itself may be displaced. If the bubbling is new and unexpected, take down the dressing and examine to see if a drainage eyelet has moved outside the chest wall as discussed earlier.

2. If the bubbling continues when you place the clamp at the chest wall, place the clamp on the patient side of the connector between the chest tube and the tubing leading to the chest drain. If bubbling stops, the leak is between the patient and the clamp.

3. If bubbling continues, move the clamp to the other side of the connector. If bubbling stops, the leak is likely coming from the connector. Check to see that the tubing is connected tightly on each side of the connector and push the tubing and connector together as tightly as possible. Then look to see if bubbling stops. If necessary, replace the connector.

4. If bubbling persists when you place the clamp on the drain side of the connector, the leak could be coming from a hole or puncture in the patient tubing.

5. If bubbling does not stop after you have clamped at intervals all the way down the tubing, the drainage unit may be cracked and may need to be replaced.

Suction

Check suction connections and tubing routinely to ensure the tubing is patent and the system is operating properly. Check that the suction control chamber on the drain is set at the level ordered, or

according to protocol. Typically, the suction level on the drain is -15 to -20cmH2O for adults; lower levels may be used for children, although there are no research studies to guide practice in this area.

If the chest drain uses a wet suction control mechanism, pinch the suction tubing closed momentarily to stop bubbling so you can see the water level in this chamber. Adjust the vacuum source (typically a wall regulator) so that there is gen- tle, continuous bubbling in the chamber. Bubbling that is too vigorous makes a lot of noise, which could disturb the patient with the chest tube as well as other patients nearby. Vigorous bubbling will cause faster evaporation and water may need to be added to maintain the desired level of suction control.

Dry suction chest drain systems that use the screw-type valve mechanism to regulate suction levels do not automatically compensate for changes in the patient's air leak or changes in vacuum source pressure the way the other dry suction drain mechanisms do. Therefore, it is important to check the suction indicator to watch for unintended changes in imposed suction.

Most one-piece chest drains have a positive pressure relief valve that prevents excess pressure from building up in the system. If someone inadvertently steps on the suction tubing, for example, or if equipment should roll over it, pressure will be vented through this valve, preventing the complication of tension pneumothorax.

# **Disconnecting The Chest Drainage Unit**

The chest drainage unit is usually disconnected and is typically replaced when the collection chamber is full, when the patient's condition has healed, or when the unit is cracked or broken.

#### To replace a unit, follow these steps:

- 1. Prepare the new unit, adding water where needed.
- 2. Untape and slightly loosen the connection between the chest tube and the stepped connector so you know you can disconnect the two when you are ready to change the drain.
- 3. Ask the patient to perform a Valsalva maneuver to force air out of the pleural space and keep air from entering while you switch the tubing. If the patient cannot do this, make the switch at the end of exhalation if the patient is breathing spontaneously or the end of inspiration of a machine generated breath.

4. Using sterile technique, clamp off the chest tube and quickly disconnect the old drainage tubing from the chest tube and replace it with new tubing connected to the new drain. (Some hospitals don't call for a clamp; follow your institution's policy and procedure guide.) Tell the patient to breathe normally when you are done and take off the clamp. Be sure to keep the clamp in plain sight so you don't forget about it. If you have trouble getting the connectors apart, take the clamp off, let the patient breathe normally, and start over.

5. Dispose of the chest drain unit according to hospital policy and procedure, following standard precautions.

In the unlikely event that the drainage unit is accidentally broken, disconnect it from the chest tube and submerge the end of the chest tube a few centimeters below the surface of a bottle of sterile water or saline. This will provide a temporary water seal to protect the patient while a new drainage unit is being set up.

# **Removing The Chest Tube**

chest tube can be removed when:

- Drainage diminishes to little or nothing
- Any air leak has disappeared
- Fluctuations in the water seal chamber stop
- \* The patient is breathing normally without any signs of respiratory distress
- \* Breath sounds are equal and at baseline for the patient
- . Chest x-ray shows the lung is re-expanded and there is no residual air or fluid in the pleural space

About 8 to 12 hours before the chest tube is removed, the physician may order that the chest tube be clamped for several hours to simulate chest tube removal and assess the patient's response. A chest x-ray may be taken about 2 hours after the tube is clamped to verify that the lung has re-expanded and that there is no residual air or fluid in the pleural space. However, recent research has shown that clinical assessment identifies respiratory compromise from air or fluid, and that a chest x-ray is not needed if the assessment is normal. Monitor the patient's respiratory status carefully during this time, and unclamp the tube if the patient develops signs or symptoms of respiratory distress.

The chest tubes are usually removed at the bedside. Prepare for the tube removal by collecting a suture set, petrolatum gauze, 4 x 4 sterile gauze pads and occlusive tape. Any other equipment will be specified by physician preference or hospital policy and procedure. Medicate the patient as ordered (see the Suggested Readings for nursing research about sensations associated with chest tube removal).

Once the dressing is removed and the anchoring (stay) suture is cut, the patient will need to exhale and perform a Valsalva maneuver to increase intrathoracic pressure as the tube is pulled out. The tube will be pulled out quickly, and the skin closure suture pulled tight to close the wound. The British Thoracic Society recommends against purse-string sutures because they turn a linear wound into a circular wound that is more uncomfortable for the patient and takes longer to heal. Once the tube is removed, the patient can then breathe normally. The prepared dressing will be placed over the site and should be taped as an occlusive dressing. A chest x-ray may be done shortly after the procedure to assure that the lung remains expanded. Monitor the patient frequently for any signs of respiratory distress after tube removal, and then at longer intervals if the assessment remains normal.

# Autotransfusion

Apatient who is bleeding heavily postoperatively, or preoperatively, from chest trauma may need to be transfused. Reinfusion of the patient's own blood, called autotransfusion, may be used as an alternative to transfusing banked blood. The blood is readily available, does not need to be crossmatched, and is easy to collect and rapidly reinfuse.

Most chest drain manufacturers have an optional in-line blood recovery bag that can be hooked up between the drainage tubing and the collection chamber so that the blood will drain into the bag before it gets to the collection chamber. When enough blood has been collected, the bag is disconnected from the patient and the drainage unit, filtered blood tubing is attached and the blood is administered to the patient.

Another option is closed loop, or continuous autotransfusion (ATS). In this method, an infusion pump is used to reinfuse the blood instead of the blood recovery bag. Shed blood that collects in the ATS collection chamber can be given back to the patient by connecting IV tubing to a port in the bottom of the chamber and using a blood-compatible infusion controller to administer the blood to the patient. This can be done hourly or on a continuous basis.

The third alternative is the self-filling ATS bag. The self-filling bag can pull blood out of the collection chamber, allowing for the most rapid autotransfusion blood collection during emergency situations where high volume blood loss occurs in a short period of time - either postoperatively or during trauma resuscitation. This approach is particularly beneficial if the amount of blood loss into the drain is unexpected; with the self-filling bag, that blood is no longer wasted in the drain until a drainage bag can be attached to the drainage tubing.

Be sure to follow all hospital policies, procedures, and protocols for handling blood, administering anticoagulants, autologous whole blood autotransfusion, pressure blood infusion, disposal, and infection control. Follow the manufacturers' instructions for use, warnings and cautions for anticoagulant medication, transfusion filters, blood infusion sets, blood- compatible infusion pumps, and pressure infusion devices prior to using any blood collection and reinfusion system. Manufacturers have limits on the amount of pressure that can be used for pressure infusion; be sure to check the instructions for use for the particular bag you are using.

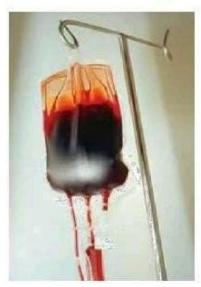

Figure 29. Blood transfusion

# **The Future Is Now: Mobile Chest Drains**

Chest drainage technology has followed trends in today's healthcare system. One of the most prominent of these trends is the move to reduce patients' lengths of stay in acute care hospitals. Shorter stays mean lower cost of care. This has led to routine fast-track programs for both cardiac and general thoracic surgery patients.

Getting patients up and walking is a critical step toward the goal of early discharge. That's difficult to accomplish if the patient is tethered to a wall suction source or has a relatively large chest drain to carry around. This has led to the development of mobile chest drains.

There are two types of mobile chest drains: one for air alone and one for both fluid and air. Mobile chest drains used to treat pneumothorax are one-way valves that allow air to leave the chest and not re-enter. The current recommendations from the American College of Chest Physicians state that patients without underlying lung disease who have small pneumothorax and are reliable for follow up may go home with a one-way valve in place. These mobile drains may be used to facilitate ambulation and reduce length of stay in hospitalized patients as well.

The first device for mobile chest drainage was the Heimlich valve, which consists of a flattened Penrose drain housed in a plastic cylinder that acts as a one-way valve. When it was introduced in Vietnam in the 1960s, it didn't matter that the device could not contain fluid drainage. To meet today's needs for a device to manage uncomplicated pneumothorax, one manufacturer has designed a latex-free, lightweight, portable device that contains a one-way valve (so air can leave the chest and not re-enter) and a 30cc fluid reservoir that collects pleural fluid so that standard precautions are maintained.

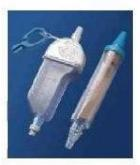

Figure 30. Closed mobile drain (L) and Heimlich

For postoperative patients who do not have significant fluid drainage, or for those who can be stepped down to a mobile device, a mini chest drain is now available. One manufacturer's device has a 500cc collection chamber, a mechanical one-way valve in place of a water seal.

an air leak monitor, and a mechanical suction regulator in a device that measures 8.5 inches tall, 5 inches wide and 1.25 inches deep. The drain can be "worn" by the patient with straps that can go over the shoulder or around the waist to encourage ambulation when suction is not required.



The first study that used mobile, mini chest drains to send patients home with prolonged air leaks after surgery was reported from Indiana University Hospital in 2005. Previously, these patients remained in the hospital, tethered to a traditional chest drain.

Over 20 months, 10% (n=50) of patients met criteria to go home; 7.8% (n=36) did go home with a mini drain. This approach saved 404 days of hospitalization. At \$2289.87 (average) per day, the savings over 20 months were about \$700 thousand. There were no significant complications and patient satisfaction was very high.

Figure 31. Mini mobile drains allow for ambulation

This newly emerging technology is designed to meet the needs of today's healthcare system as surgical technology changes to allow for less invasive cardiothoracic procedures. A preliminary study from the University of North Texas Health Science Center that examined using the mini chest drain showed a 72% reduction in the delay until full ambulation in patients with pulmonary wedge resection and a 40% reduction in length of stay. Look for more studies about the relationship between the portability of chest drainage systems, early ambulation and length of stay in the future.

# Summary

You have just reviewed the principles of chest drainage and the steps involved in implementing safe, effective care for your patients. Incorporating this knowledge into your daily practice will help you manage patients with chest tubes more confidently, and allow you to help choose chest drainage systems and devices that best meet the needs of your patients, your hospital and your health care system.

### Glossary

Alveoli	Thin-walled, sac-like dilations of the bronchioles, alveolar ducts, and alveolar sacs, across which gas exchange occurs between alveolar air and the pulmonary capillaries.
Autologous	Originating with the same individual, especially from the tissues or fluids (e.g., autologous blood).
Autotransfusion	Procedure in which blood is collected from a patient and reinfused into that same patient's circulation. Also known as autologous autotransfusion.
Bronchus	One of the larger branches of the trachea, a connecting airway that leads to the lungs.
Cardiac Tamponade	External compression of the heart by fluid in the pericardial sac, eventually limiting filling capacity, venous return and cardiac output.
Chylothorax	Accumulation of milky lymphatic fluid in the pleural space, usually on the left.
Diaphragm	Musculomembranous partition between the abdominal and thoracic cavities.
Dyspnea	Shortness of breath; a subjective difficulty or distress in breathing, usually associated with disease of the heart or lungs.
Emphysema	Increase in the size of the air spaces distal to the terminal bronchioles, with destructive changes in their walls and reduction in their number.
Empyema	Presence of pus in a pleural cavity. Also called Pyothorax.
Exsanguination	Excessive loss of blood due to internal or external hemorrhage.
Hemopneumothorax	Accumulation of air and blood in a pleural cavity.
Hemothorax	Collection of blood in a pleural cavity, usually the result of traumatic injury.
Infusion Pump	Device that controls the rate of fluid delivered to the patient through a vascular access device.
Intercostal	Between the ribs.

Manometer	Instrument that measures liquid or gaseous pressure. The measurement is usually	
	given in millimeters of mercury (mmHg) or centimeters of water (cmH2O).	
Mediastinal Shift	Compression of the central mediastinal cavity toward the opposite lung in response to a tension pneumothorax. May lead to collapse of the lung and compression of the large veins that return blood back to the heart, decreasing blood pressure and causing extreme respiratory distress.	
Mediastinum	Space between the two lungs that contains the heart and its large vessels, the trachea, esophagus, thymus, lymph node, and other structures and tissues.	
Pericardium	Membranous sac covering the heart. It has two layers that form a potential cavity known as pericardial cavity or pericardial sac.	
Pleura Serous membrane enveloping the lungs and lining the walls of the pleural cavity. Parietal pleura: the pleura that lines the different parts of the wall of the pleural cavity. Visceral (pulmonary) pleura: the pleura that covers the lungs.		
Pleural Effusion	Escape of fluid from the blood vessels or lymphatics into the pleural space.	
Pleural Space	Potential space between the parietal and pulmonary pleurae.	
Pneumothorax	Presence of air or gas in the pleural cavity. Closed pneumothorax: Air enters the pleural space from an opening in the lung. The chest wall remains intact. Open pneumothorax: An opening in both the chest wall and the lung that allows air to enter the pleural space. Also called a sucking chest wound. Spontaneous pneumothorax: Air enters the pleural space without obvious trauma to the lung or chest wall; most common in patients with advanced emphysema and blebs, or in young, tall men after a growth spurt. Tension pneumothorax: Air is trapped in the pleural space, is trapped, and during exhalation, intrathoracic pressure builds to levels higher than atmospheric pressure. This pressure build-up compresses the lung and may displace the mediastinum toward the opposite side.	
Positive Pressure Relie Valve (PPRV)	A valve on a chest drain that prevents pressure above atmospheric pressure from building up in the system.	
Postoperative Autotransfusion	Collection and reinfusion of the patient's blood shed from the mediastinum, pleural cavity or joint space after surgery.	
Pyothorax	See Empyema.	
Serosanguineous	Liquid drainage that contains both serum and blood, usually pink or straw-colored.	

Sternum	Breastbone.
Subcutaneous Emphysema	Presence of air in the interstices of the subcutaneous tissue.
Thoracostomy	Creating an opening in the thoracic cavity to drain unwanted air or fluid.
Thoracotomy	Incision into the chest wall.
Thorax	Chest; upper part of the trunk between the neck and the abdomen.
Trachea	Windpipe.

## **Suggested Readings**

Abramov D, Yeshaaiahu M, Tsodikov V, et al: Timing of chest tube removal after coronary artery bypass surgery. *Journal of Cardiac Surgery* 2005;20:142-146.

Adrales G, Huynh T, et al.: A thoracostomy tube guideline improves management efficiency in trauma patients. *Journal of Trauma* 2002;52:210-216.

Ahrens T, Coleman RH: Ask the Experts: lung volume reduction surgery. Critical Care Nurse 1997;17(1):88-89.

Alphonso N, Tan C, Utley M, et al: A prospective randomized controlled trial of suction versus non-suction to the under- water seal drains following lung resection. *European Journal of Cardiothoracic Surgery* 2005;27:391-394.

Anderson B, Higgins L, Rozmus C: Critical pathways: application to selected patient outcomes following coronary artery bypass graft. *Applied Nursing Research* 1999;12(4):168-174.

Antunes G, Neville E, Duffy J, Ali N: BTS guidelines for the management of malignant pleural effusions. *Thorax* 2003;58(Suppl II):ii29-ii38.FREE

Ayed AK: Suction versus water seal after thoracoscopy for primary spontaneous pneumothorax prospective randomized study. *Annals of Thoracic Surgery* 2003;75:1593-1596.

Baumann MH: Less is more? Chest 2001;120(1):1-3.

Baumann MH:What size chest tube? What drainage system is ideal? And other chest tube management options. *Current Opinions in Pulmonary Medicine* 2003;9:276-281.

Baumann MH, Patel PB, Roney CW, Petrini MF: Comparison of function of commercially available pleural drainage units and catheters. *Chest* 2003;123:1878-1886.**FREE** 

Baumann MH, Strange C, et al. for the AACP Pneumothorax consensus group: Management of spontaneous pneumothorax: an American College of Chest Physicians Delphi consensus statement. *Chest* 2001;119(2):590-602.FREE

Beaulieu Y, Marik PE: Bedside ultrasonography in the ICU: part 1. Chest 2005;128(2):881-895.

Beaulieu Y, Marik PE: Bedside ultrasonography in the ICU: part 2. Chest 2005;128(3):1766-1781.

Berger P, Leemans R, Kuiper MA, van der Voort PHJ: Uncommon complications during chest tube placement: a potential role of tube material. *Intensive Care Medicine* 2003;29:1610-1611.

**Broscious SK:** Music: an intervention for pain during chest tube removal after open heart surgery. *American Journal of Critical Care* 1999;8(6):410-415.

Burrows CM, Mathews WC, Colt HG: Predicting survival in patients with recurrent symptomatic malignant pleural effu- sions. Chest 2000;117(1): 73-78.FREE

Capps JS, Tyler ML, Rusch VW, Pierson DJ: Potential of chest drainage units to evacuate bronchopleural air leaks. Chest 1988;93:S:57S. [classic for discussion of physics]

Carroll P: A guide to mobile chest drains. RN 2002;65(5):56-60,65.

Carroll P: Ask the experts: dry suction chest drainage system. Critical Care Nurse 2003;23(4):73-74.

Carroll P: Chest tubes made easy. RN 1995;58(12):46-56.

Carroll P: Exploring chest drain options. RN 2000;63(10):50-54.

Carroll P: Mobile chest drainage: coming soon to a home near you. Home Healthcare Nurse 2002;20(7):434-441

Cerfolio RJ, Bass C, Katholi CR: Prospective randomized trial compared suction versus water seal for air leaks. Annals of Thoracic Surgery 2001;71(5):1613-1617.

Cerfolio RJ, Bryant AS, Bass CS, Alexander JR, Bartolucci AA: Fast tracking after Ivor Lewis esophagogastrectomy. Chest 2004;126(4):1187-1194.FREE

Cerfolio RJ, Bryant AS, Singh S, Bass CS, Bartolucci AA: The management of chest tubes in patients with a pneumothorax and an air leak after pulmonary resection. Chest 2005; 128(2):816-820.

Cerfolio RJ, Pickens A, Bass C, Katholi C: Fast-tracking pulmonary resections. Journal of Thoracic and Cardiovascular Surgery 2001; 122(2):318-324.

Cerfolio RJ, Price TN, Bryant AS, Sale Bass C, Bartolucci AA: Intracostal sutures decrease the pain of thoracotomy. Annals of Thoracic Surgery 2003;76:407-12

Chen KY, Jerng JS, et al.: Pneumothorax in the ICU: patient outcomes and prognostic factors. Chest 2002 Aug;122(2):678- 83. FREE

Cheng DC, Wall C, et al.: Randomized assessment of resource use in fast-track cardiac surgery 1-year after hospital dis- charge. Anesthesiology 2003; Mar; 98(3); 651-657.

Collop NA, Kim S, Sahn SA: Analysis of tube thoracostomy performed by pulmonologists at a teaching hospital. Chest 1997;112(3):709-713.FREE

Cox JE Chiles C, McManus CM, Aquino SL, Choplin RH:Transthoracic needle aspiration biopsy: variables that affect risk of pneumothorax. Radiology 1999;212(1):165-168. FREE

Crocker HL, Ruffin RE: Patient-induced complications of a Heimlich flutter valve. Chest 1998;113(3), 838-839.

Daganou M, Dimopoulou I, et al.: Respiratory complications after coronary artery bypass surgery with unilateral or bilat- eral internal mammary artery grafting. Chest 1998;113(5):1285-1289.FREE

Davies CWH, Gleeson FV, Davies RJO for the Pleural Diseases Group, Standards of Care Committee, British Thoracic Society: BTS guidelines for the management of pleural infection. Thorax 2003;58(Suppl II):ii18-ii28.FREE

Drazen JM, Epstein AM: Guidance concerning surgery for emphysema. Editorial. NEJM 2003;348:2134-2136.

Fishman A, Martinez F, et al. for the National Emphysema Treatment Trial Research Group. A randomized trial comparing lungvolume-reduction surgery with medical therapy for severe emphysema. NEJM 2003;348:2059-2073.FREE

Fox V, Gould D, Davies N, Owen S: Patients' experiences of having an underwater seal chest drain: a replication study.

Journal of Clinical Nursing 1999;8:684-692.

Godden J, Hiley C: Managing the patient with a chest drain: a review. Nursing Standard 1998;12(32):35-39.

Golden P: Follow-up chest radiographs after traumatic pneumothorax or hemothorax in the outpatient setting: a retro- spective review. International Journal of Trauma Nursing 1999;5(3):88-94.

Gordon PA, Norton JM, Guerra JM, Perdue ST: Positioning of chest tubes: effects on pressure and drainage. American

Journal of Critical Care 1997;6(1):33-38.

Gray DT, Veenstra DL: Comparative economic analyses of minimally invasive direct coronary artery bypass surgery.

#### Journal of Thoracic and Cardiovascular Surgery 2003;125:618-624.

Hagl C, Harringer W, Gohrbandt B, Haverich A: Site of pleural drain insertion and early postoperative pulmonary function following coronary artery bypass grafting with internal mammary artery. Chest 1999;115(3):757-761.FREE

Hayes DD: Stemming the tide of pleural effusions. Nursing Management 2001;32(12):30-34.

Hazelrigg SR, Cetindag IB, Fullerton J: Acute and chronic pain syndromes after thoracic surgery. Surgical Clinics of North America 2002;82(4):849-865.

Heimlich HJ: Valve drainage of the pleural cavity. Diseases of the Chest 1968;53(3):282-287.

Henry M, Arnold T, Harvey J for the Pleural Diseases Group, Standards of Care Committee, British Thoracic Society: BTS guidelines for the management of spontaneous pneumothorax. Thorax 2003;58(Suppl II):ii39-ii52.FREE

Houston S, Jesurum J:The quick relaxation technique: effect on pain associated with chest tube removal. Applied Nursing Research 1999;12(4):196-205.

40

Hyde J, Sykes T, Graham T: Reducing morbidity from chest drains [editorial]. British Medical Journal 1997;314:914-915. FREE.

Irwin JP, O-Yurvati A, Peska D: Rapid ambulation post-thoracotomy with the Atrium Express Mini-500 system.2003; University of North Texas Health Science Center poster presentation.

Jones PM, Hewer RD, Wofenden HD, Thomas PS: Subcutaneous emphysema associated with chest tube drainage. Respirology 2001;6:87-89.

Kinney MR, Kirchhoff KT, Puntillo KA: Chest tube removal practices in critical care units in the United States. American Journal of Critical Care 1995;4(6):419-424.

Kirkwood P: Ask the experts: chest tube care and transport. Critical Care Nurse 2002;22(4):70-72.

Kirkwood P: Ask the experts: removing chest tubes and suction bubbling. Critical Care Nurse 2000;20(3):97-98.

# Ko JP: Factors influencing pneumothorax rate at lung biopsy: are dwell time and angle of pleural puncture contributing factors? Radiology 2001; 218(2), 491-496. FREE

Krishnan JA, Brower RJ: High-frequency ventilation for acute lung injury and ARDS. Chest 2000;118(3):795-807.

FREE

Lazar HL, Fitzgerald CA, et al.: Early discharge after coronary artery bypass graft surgery: are patients really going home earlier? Journal of Thoracic and Cardiovascular Surgery 2001;121(5):943-950.

Laws D, Neville E, Duffy J for the Pleural Diseases Group, Standards of Care Committee, British Thoracic Society.: BTS guidelines for the insertion of a chest drain. Thorax 2003;58(Suppl II):ii53-ii59.FREE Leavitt BJ, O'Connor GT, et al.: Use of the internal mammary artery graft and in-hospital mortality and other adverse out- comes associated with coronary artery bypass surgery. Circulation 2001;103:507-512. FREE

Leonard M:A 21-year-old man with pneumothorax, subcutaneous emphysema, and a persistent air leak after chest tube insertion. Journal of Emergency Nursing 2003;29:5:425-426.

Lichtenstein DA, Meziere G, et al: Ultrasound diagnosis of occult pneumothorax. Critical Care Medicine 2005;33(6):1231- 1238.

Linden PA, Bueno R, et al: Lung resection in patients with preoperative FEV1 < 35% predicted. Chest 2005;127(6):1984- 1990.FREE

Luchette FA, Barrie PS, et al.: Practice management guidelines for prophylactic antibiotic use in tube thoracostomy for traumatic hemopneumothorax: the EAST practicemanagementguidelinesworkgroup.JournalofTrauma 2000;48(4):753-757.

Marshall MB, Deeb ME et al: Suction vs water seal after pulmonary resection: a randomized prospective study. *Chest* 2002;121(3):831-835.**FREE** 

## Martino K, Merrit S, et al.: Prospective randomized trial of thoracostomy removal algorithms. *Journal of Trauma* 1999;46(3):369-373.

Maskell NA, Butland RJA for the Pleural Diseases Group, Standards of Care Committee, British Thoracic Society.: BTS guidelines for the investigation of a unilateral pleural effusion in adults. *Thorax* 2003;58(Suppl II):ii8-ii17.FREE

McKenna RJ, Fischel RJ, Brenner M, Gelb AF: Use of the Heimlich valve to shorten hospital stay after lung reduction sur- gery for emphysema. *Annals of Thoracic Surgery* 1996;61:1115-1117.

Mimnaugh L,Winegar M, Mabrey Y, Davis, JE: Sensations experienced during removal of tubes in postoperative patients.

Applied Nursing Research 1999;12(2):78-85.

Munnell ER: Thoracic drainage. Annals of Thoracic Surgery 1997;63:1497-1502.

National Cancer Institute: Malignant pleural effusion. 1998.

National Emphysema Treatment Trial Research Group: Rationale and design of the National Emphysema Treatment Trial: a prospective randomized trial of lung volume reduction surgery. *Chest* 1999;116:1750-1761. **FREE** 

Obney J, Barnes MJ, Lisagor PG, Cohen DJ: Is bigger better for draining the mediastinum and thorax? [abstract] *Chest* 2000;118(4):116S.

Owen S, Gould D: Underwater seal chest drains: the patient's perspective. Journal of Clinical Nursing 1997;6(3):215-225.

Pacanowski JP,Waack ML, et al.: Is routine roentgenography needed after closed tube thoracostomy removal? Journal of Trauma 2000;48(4):684-688.

**Powner DJ: A review of "chest tubes" during donor care and after transplantation.** *Progress in Transplantation* 2002;12:61-67.

Puntillo KA:Effects of interpleural bupivacaine on pleural chest tube removal pain:a randomized,controlled trial. *American Journal of Critical Care* 1996;5(2):102-108.

Puskas JD, Williams WH, et al.: Off pump coronary artery bypass grafting provides complete revascularization with reduced myocardial injury, transfusion requirements, and length of stay: A prospective, randomized comparison of two hundred unselected patients undergoing off-pump versus conventional coronary artery bypass grafting. *Journal of Thoracic and Cardiovascular Surgery* 2003;125(4):797-808.

Putnam, JB: Malignant pleural effusions. Surgical Clinics of North America 2002;82(4):867-883.

Ramsey SD, Berry K, et al. for the National Emphysema Treatment Trial Research Group: Cost effectiveness of lung-vol- ume-reduction surgery for patients with severe emphysema. NEJM; 2003;348:2092-2102.FREE

Roch A,Bojan M,Michelet P,et al:Usefulness of ultrasonography in predicting pleural effusions > 500ml in patients receiv- ing mechanical ventilation. Chest 2005;127(1):224-232.FREE

Roman M, Weinstein A, Macaluso S: Primary spontaneous pneumothorax. MedSurg Nursing 2003;12(3):161-169.

Russo L,Wiechmann RJ, et al.: Early chest tube removal after video-assisted thoracoscopic wedge resection of the lung.

#### Annals of Thoracic Surgery 1998;66:1751-1754

Sahn SA: Malignant pleural effusions. Seminars in Respiratory and Critical Care Medicine 2001;22(6):607-615.

Saji H, Nakamura H, et al.:The incidence and the risk of pneumothorax and chest tube placement after percutaneous CT- guided lung biopsy. Chest 2002;121(5):1521-1526. FREE

Sandrick K:Fast tracking surgical management improves patient outcomes and reduced hospital length of stay. American College of Surgeons 1999.

Schlenker, EH: Cardiopulmonary anatomy and physiology. In: Hess, DR, MacIntyre, NR, Mishoe, SC, Galvin,WF,Adams,AB, Saposnick, AB (Eds.), Respiratory care principles and practice. WB Saunders Company Philadelphia 2002. pp.284.

Schmelz JO, Johnson D, Norton JM, Andrews M, Gordon PA: Effects of position of chest drainage tube on volume drained and pressure. American Journal of Critical Care 1999;8(5):319-323.

Schmidt U, Stalp M, Gerich T, Blauth M, Maull KI, Tscherne H: Chest tube decompression of blunt chest injuries by physi- cians in the field: effectiveness and complications. Journal of Trauma 1998;44(1):98-100.

Scholz JA:Nursing practice issues and answers. Issue:may a registered nurse remove a chest tube? Ohio Nurses Review 1997;72(4):16.

Stolz AJ, Schutzner J, Lischke R, Simonek J, Pafko P: Predictors of prolonged air leak following pulmonary lobectomy.

European Journal of Cardiothoracic Surgery 2005;27:334-336.

Tang A, Hooper T, Hasan R: A regional survey of chest drains: evidence-based practice. Postgraduate Medical Journal 1999;75:471-474.FREE

Tang ATM,Velissaris TJ,Weeden DF:An evidence-based approach to drainage of the pleural cavity:evaluation of best prac- tice. Journal of Evaluation in Clinical Practice 2002;8(3):333-340.

Tattersall DJ, Traill ZC, Gleeson FV: Chest drains: does size matter? Clinical Radiology 2000;55:415-421.

Thompson SC, Wells S, Maxwell M: Chest tube removal after cardiac surgery. *Critical Care Nurse* 1997;17(1):34-38. Vricella LA, Trachiotis GD: Heimlich valve in the management of pneumothorax in patients with advanced AIDS. *Chest* 2001;120(1):15-18.FREE

Wakai A: Spontaneous pneumothorax. Clinical Evidence 2004;11:1947-1955.

Wallen M, Morrison A, Gillies D, O'Riordan E, Bridge C, Stoddart F: Mediastinal chest drain clearance for cardiac surgery (Cochrane Review). The Cochrane Library. *Cochrane Database of Systematic Reviews* 2004;4: CD003042

Ware JH: The national emphysema treatment trial - how strong is the evidence? NEJM 2003;348:2055-2056.

Weissberg D: Pneumothorax: Experience with 1,199 patients. *Chest* 2000;117:1279-1285.

FREE

White **PF**, Rawal S, et al.: Use of continuous local anesthetic infusion for pain management after median sternotomy. *Anesthesiology* 2003; 99(4): 918-923.

Yamagami T, Nakamura T, Iida S, Kate T, Nishimura T: Management of pneumothorax after percutaneous CT-guided lung biopsy. *Chest* 2002:121:1159-1164.**FREE** 

### **Classic References**

Capps JS, Tyler ML, Rusch VW, Pierson DJ: Potential of chest drainage units to evacuate broncho-pleural air leaks. *Chest* 1985;88S:57S. [classic for discussion of physics]

Carroll PL: The principles of vacuum and its use in the hospital environment. 1995. Ohmeda, Inc.; Columbia, MD. [classic for discussion of physics]

**Duncan C,Erickson R:Pressures associated with chest tube stripping.** *Heart & Lung* 1992;11(2):166-171. [classic on chest tube manipulation]

Duncan CR, Erickson RS, Weigel RM: Effect of chest tube management on drainage after cardiac surgery. *Heart & Lung* 1987;16(1):1-9. [classic on chest tube manipulation]

Gift AG, Bolgiano CS, Cunningham J: Sensations during chest tube removal. *Heart & Lung* 1991;20(2):131-137. [classic on chest tube removal]

Gordon P, Norton JM: Managing chest tubes: what is based on research and what is not? *Dimensions of Critical Care Nursing* 1995;14(1):14-16. [early evidence-based practice]

Gordon P, Norton JM, Merrel R: Refining chest tube management: analysis of the state of practice. *Dimensions of Critical Care Nursing* 1995;14(1):6-13. [early evidence-based practice]

Heimlich HJ: Valve drainage of the pleural cavity. *Diseases of the Chest* 1968;53(3):282-287. [first mention of Heimlich valve in the literature by its inventor]

Kam AC,O'Brien M,Kam PCA:Pleural drainage systems. Anaesthesia 1993;48:154-161. [classic for discussion of physics]

Powner DJ, Cline CD, Rodman GH: Effect of chest-tube suction on gas flow through a bronchopleural fistula. *Critical Care Medicine* 1985;13(2):99-101. [classic for discussion of physics]

Rusch VW, Capps JS,Tyler ML, Pierson DL:The performance of four pleural drainage systems in an animal model of bron- chopleural fistula. *Chest* 1988;93:859-863. [classic for discussion of physics and gas flow]

## Suggested Readings Regarding Chest Tube Stripping

Duncan C, Erickson R: Pressures associated with chest tube stripping. Heart & Lung 1982;11(2):166-171.

Duncan CR, Erickson RS, Weigel RM: Effect of chest tube management on drainage after cardiac surgery. *Heart & Lung* 1987;16(1):1-9.

Gordon P, Norton JM: Managing chest tubes: what is based on research and what is not? *Dimensions of Critical Care Nursing 1995;14(1):14-16.* 

Gordon P, Norton JM, Merrel R: Refining chest tube management: analysis of the state of practice. *Dimensions of Critical Care Nursing* 1995;14(1):6-13.

Gross, SB: Current challenges, concepts and controversies in chest tube management. AACN Clinical Issues in Critical Care 1993;4(2):260-275.

Isaacson JJ, George LT, Brewer MJ: The effect of chest tube manipulation on mediastinal drainage. *Heart & Lung* 1986;15(6):601-605.

Lim-Levy F, Babler SA, DeGroot-Kosolcharoen J Kosolcharoen P, Kroncke GM: Is milking and stripping chest tubes really necessary? *Annals of Thoracic Surgery* 1986;42(1):77-80.

Oakes LL, Hinds P, et al.: Chest tube stripping in pediatric oncology patients: an experimental study. *American Journal of Critical Care* 1993;2(4):293-301.

Pierce JD, Piazza D, Naftel DC: Effects of two chest tube clearance protocols on drainage in patients after myocardial revascularization surgery. *Heart & Lung* 1991;20(2):125-130.

Teplitz L: Update: Are milking and stripping chest tubes really necessary? Focus on Critical Care 1991;18(6):506-511.

Wallen M, Morrison A, Gillies D, O'Riordan E, Bridge C, Stoddart F: Mediastinal chest drain clearance for cardiac surgery (Cochrane Review). The Cochrane Library. Cochrane Database of Systematic Reviews 2004;4: CD003042